Caso 1

Mujer de 52 años. Aneurisma gigante con edema asociado









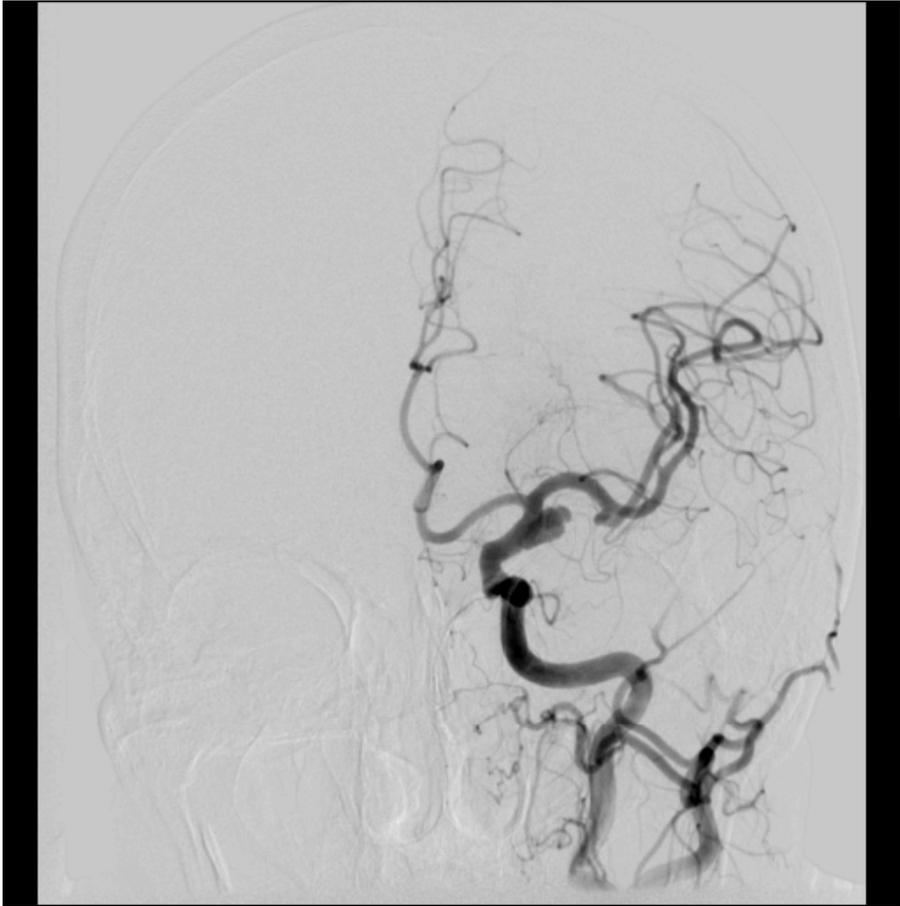

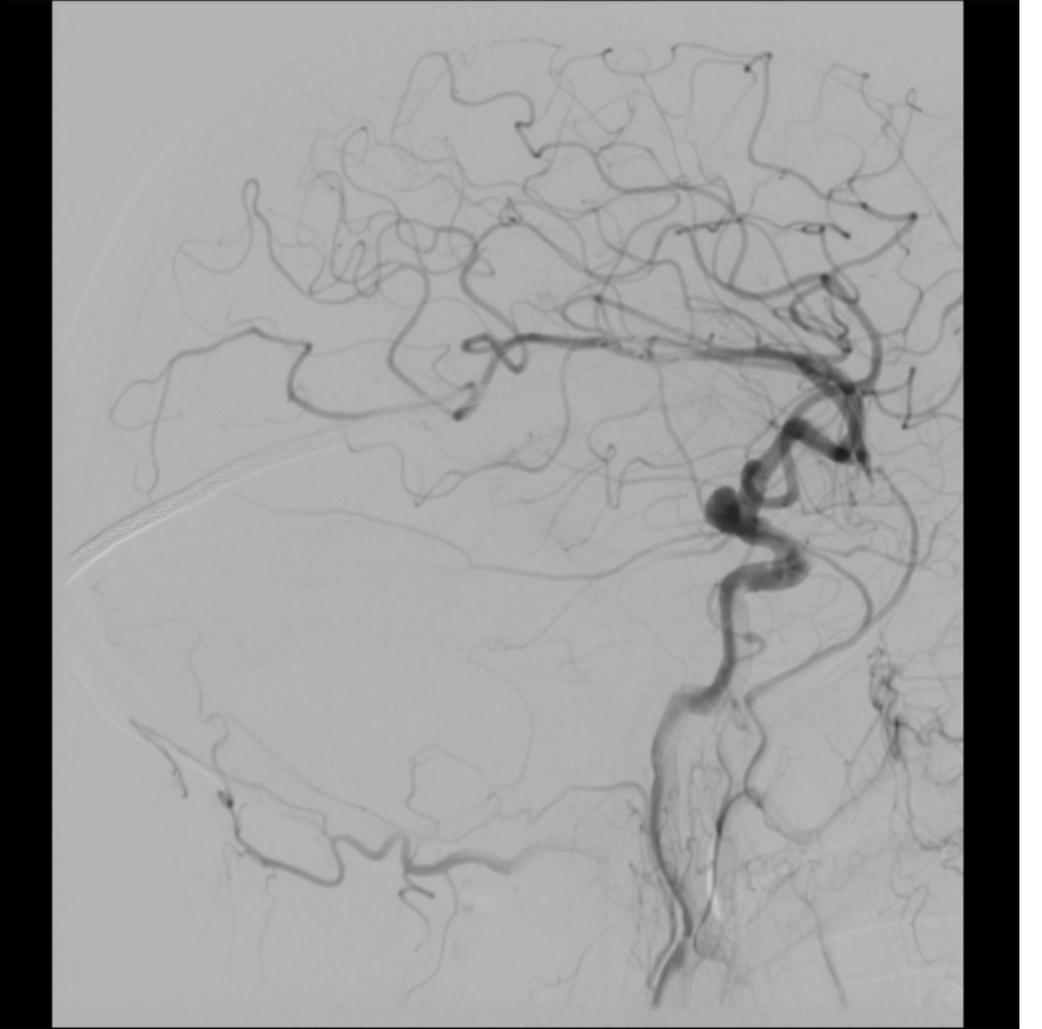

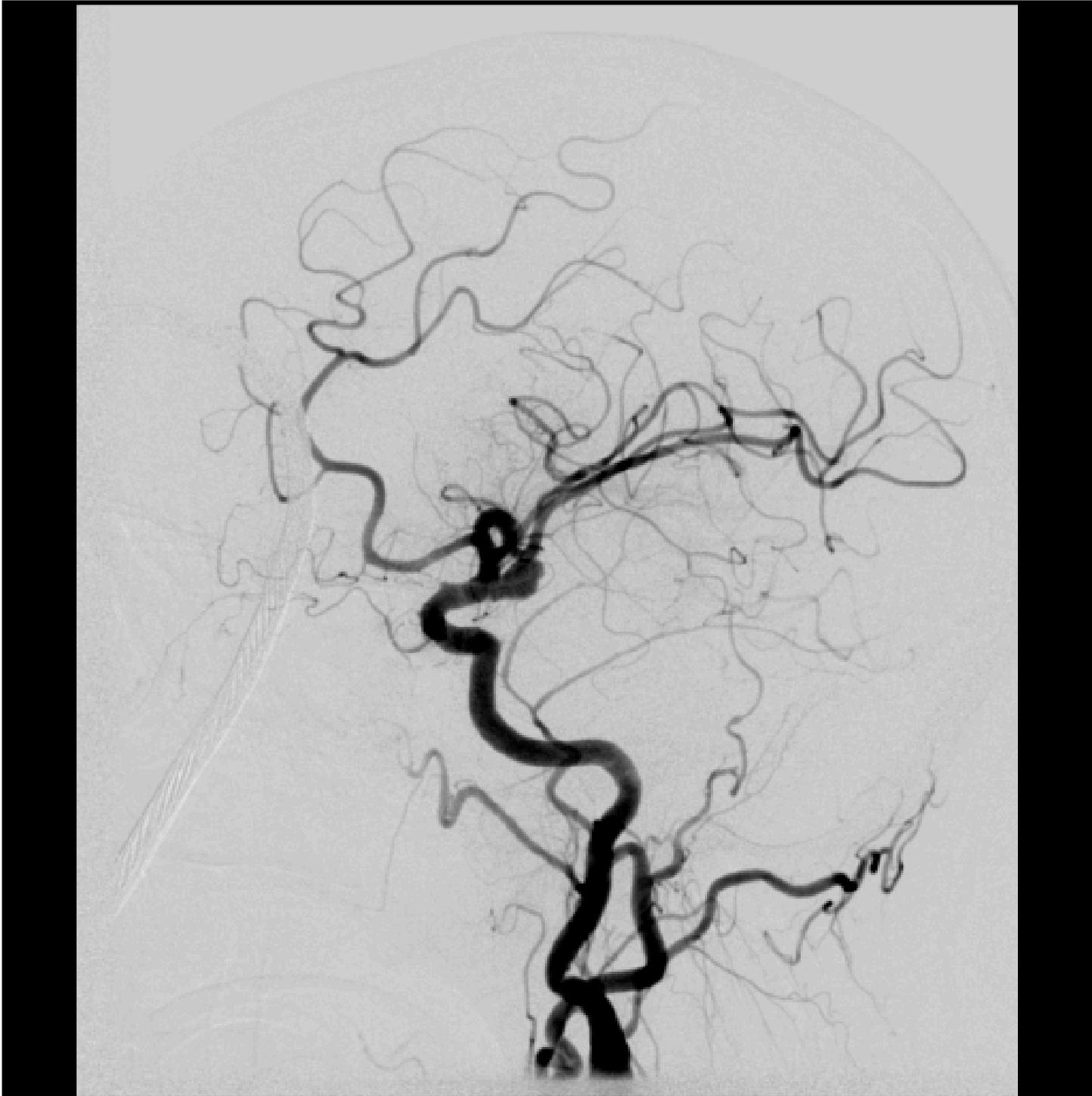

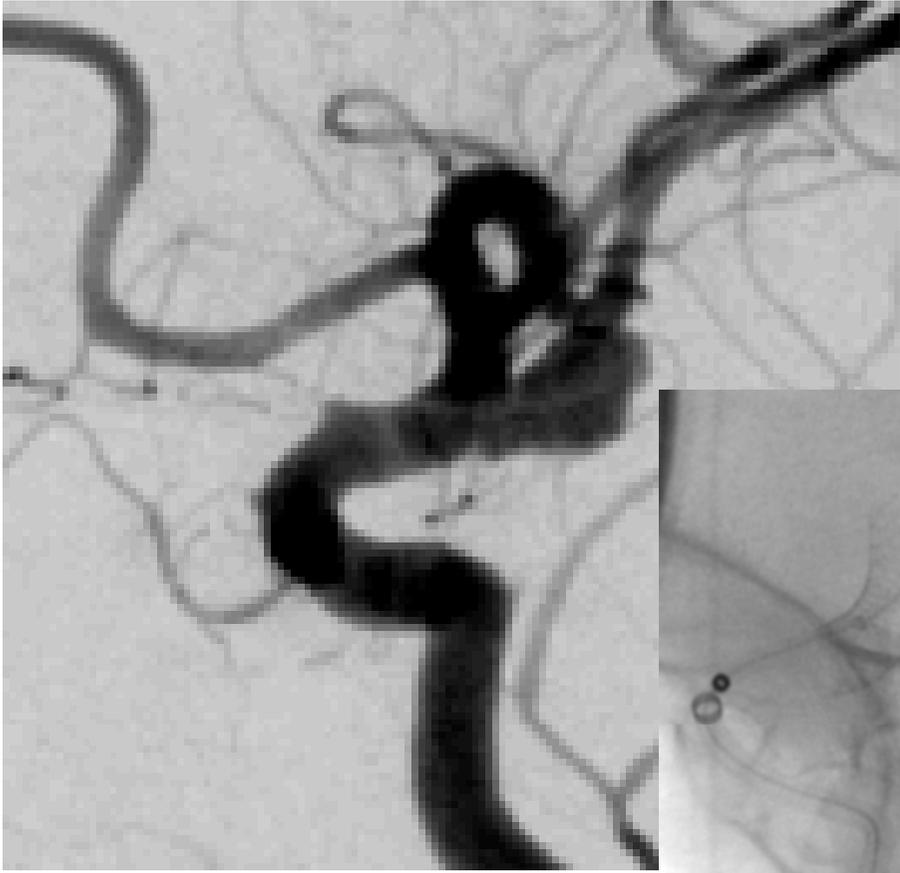

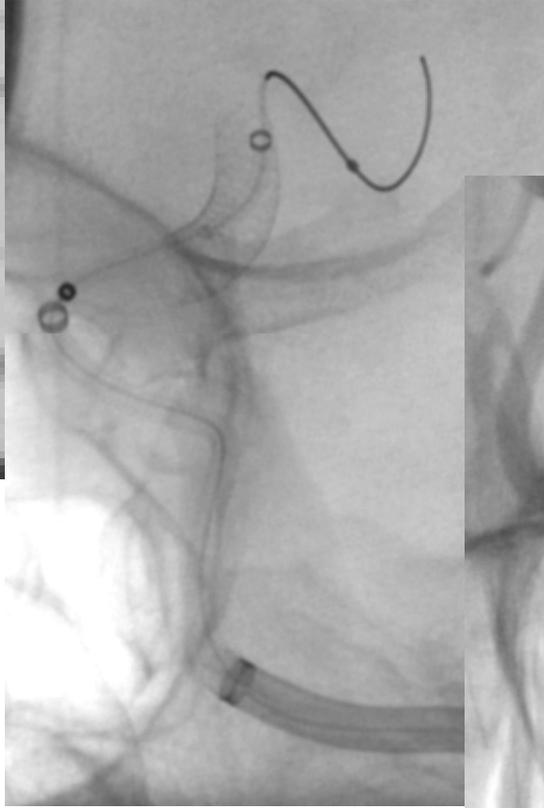

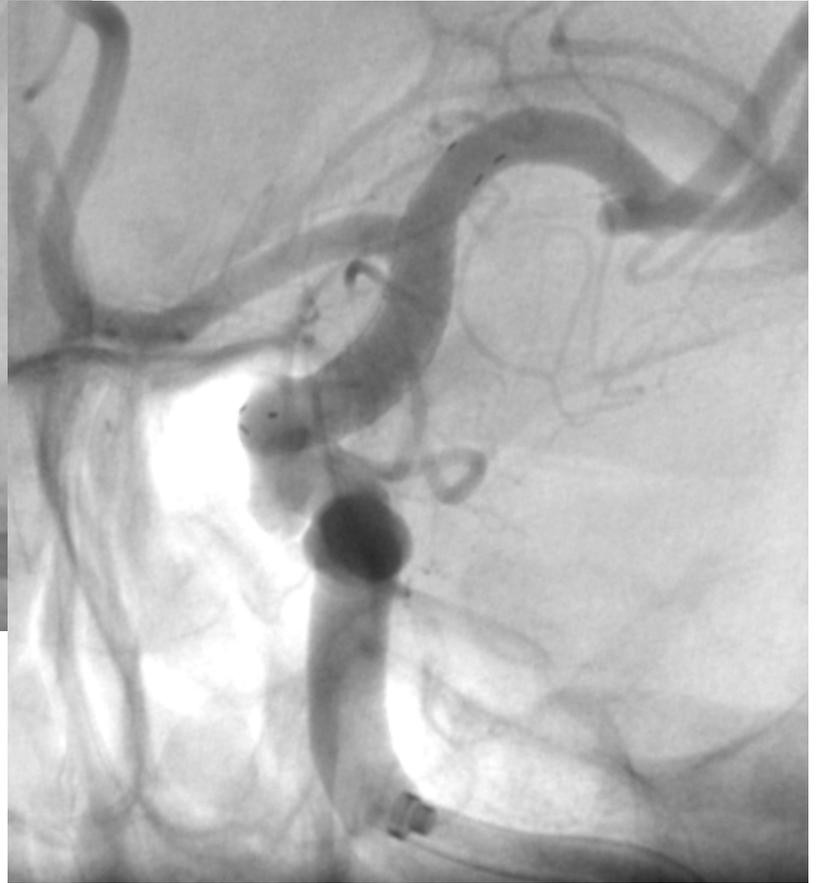

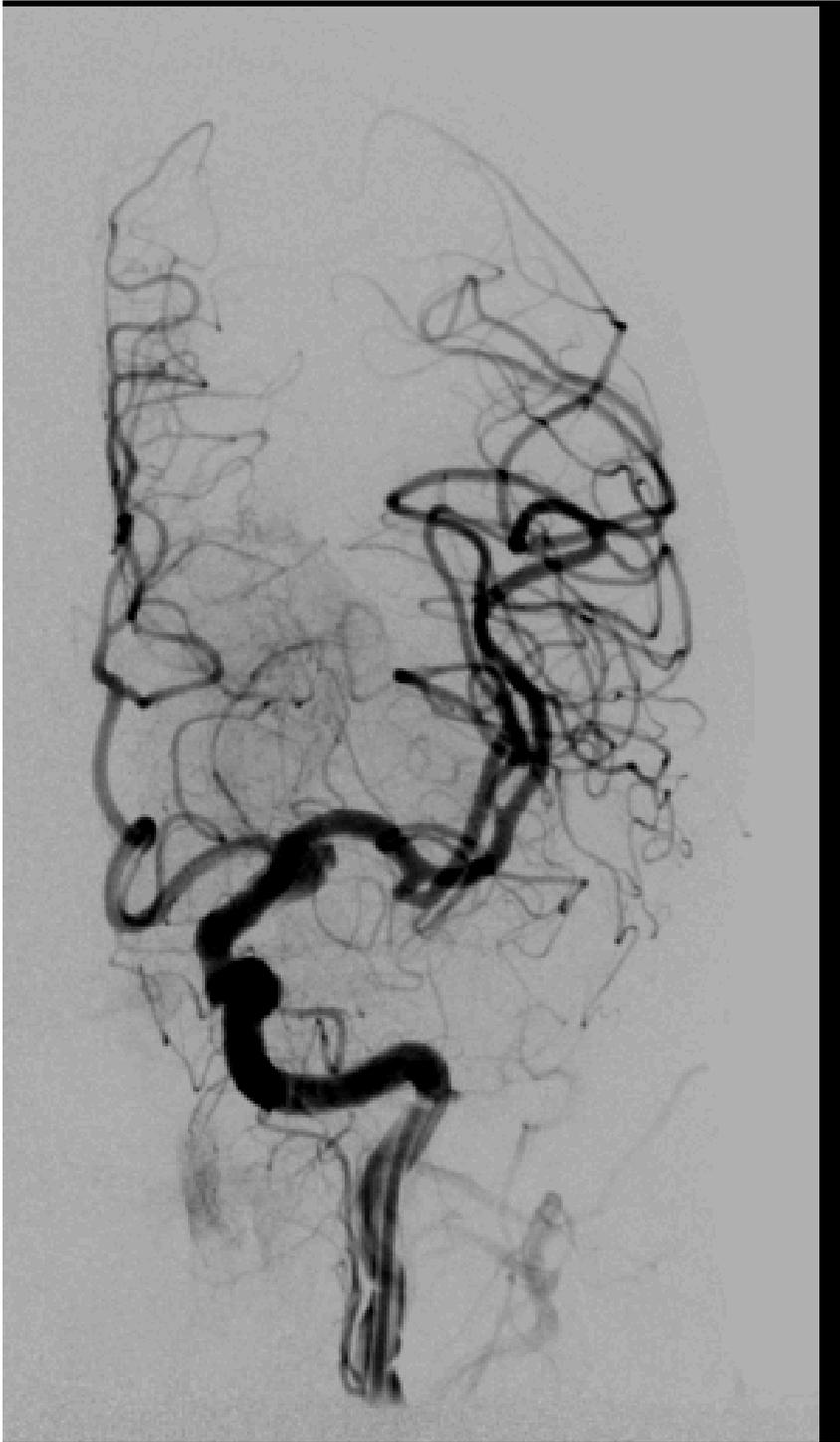

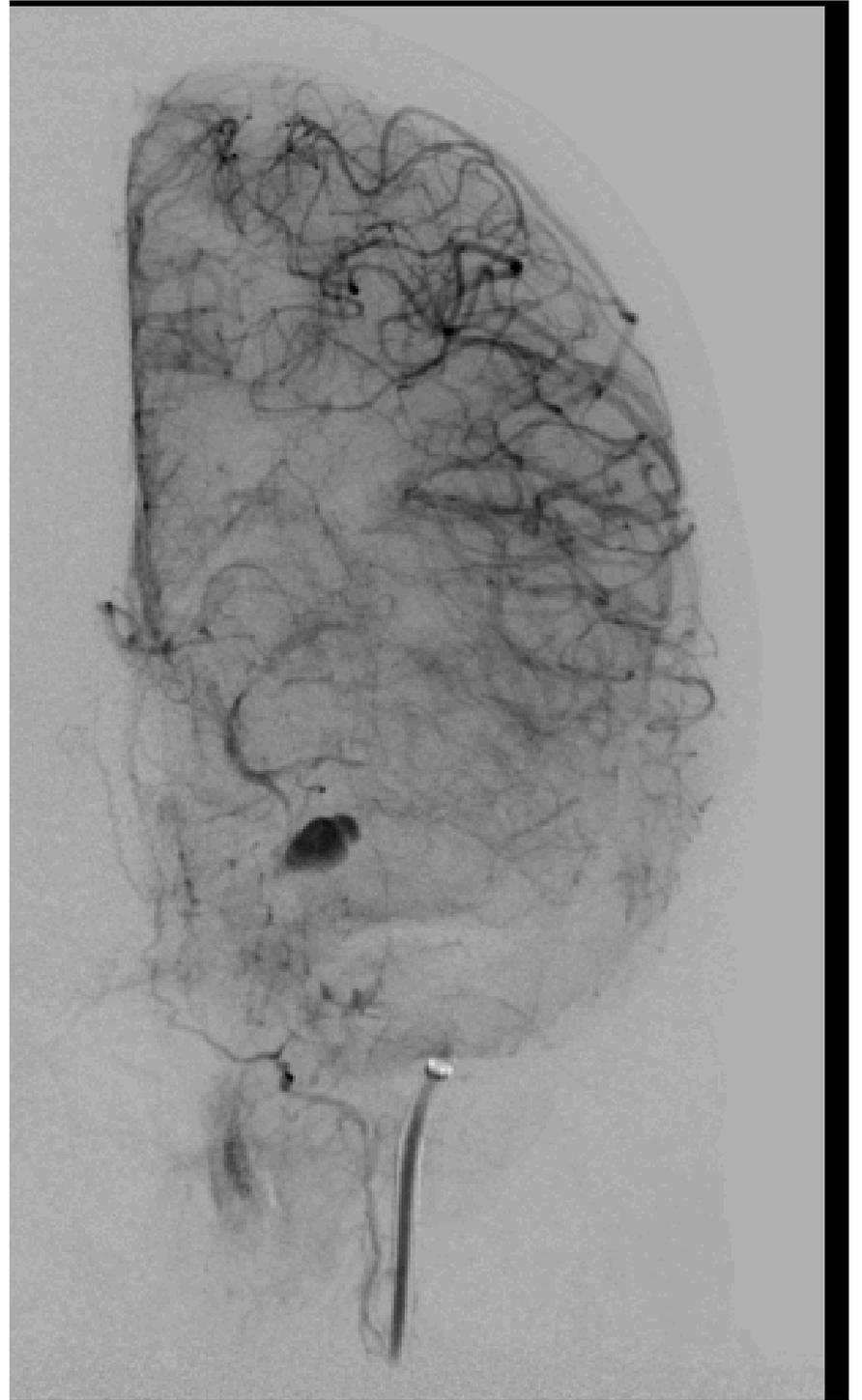

Caso 2

Mujer de 45 años. Cefalea en trueno con datos de alarma

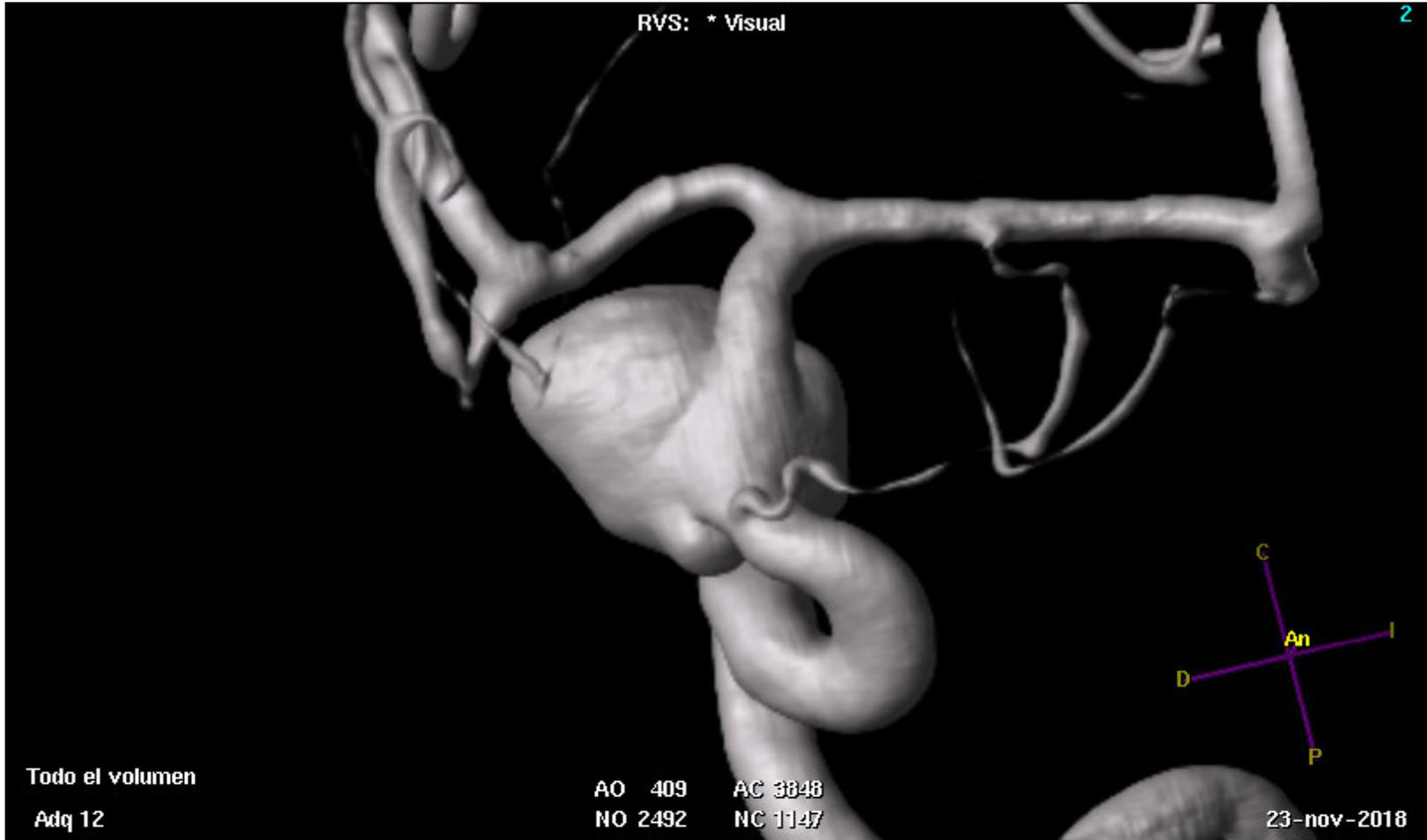

Todo el volumen
Adq 12

AO 409 AC 3848
NO 2492 NC 1147

23-nov-2018







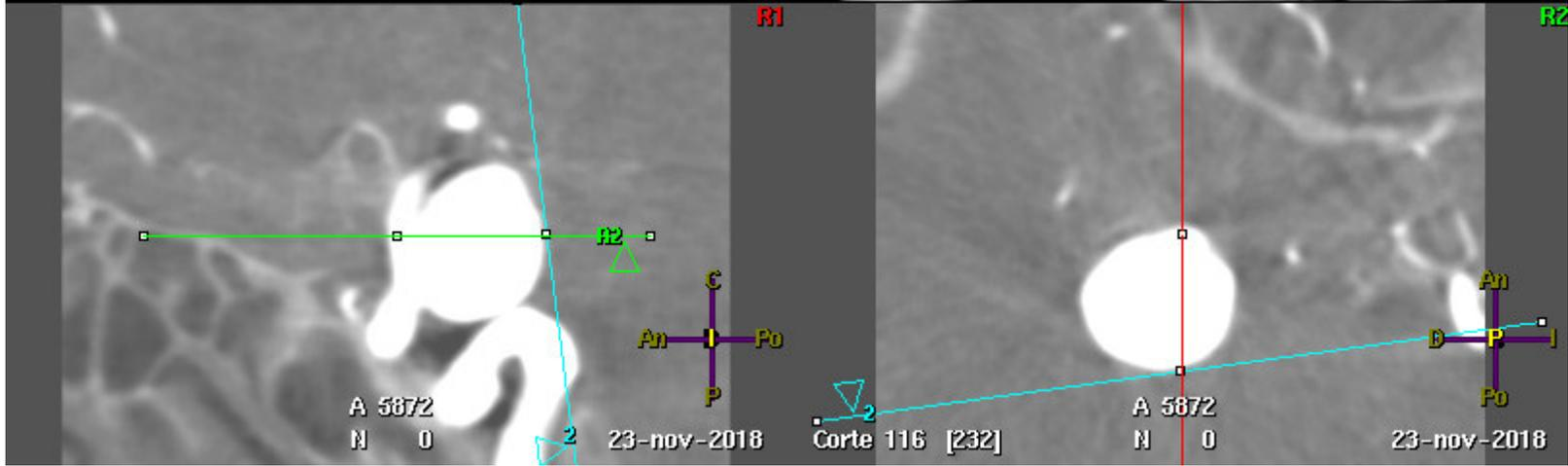

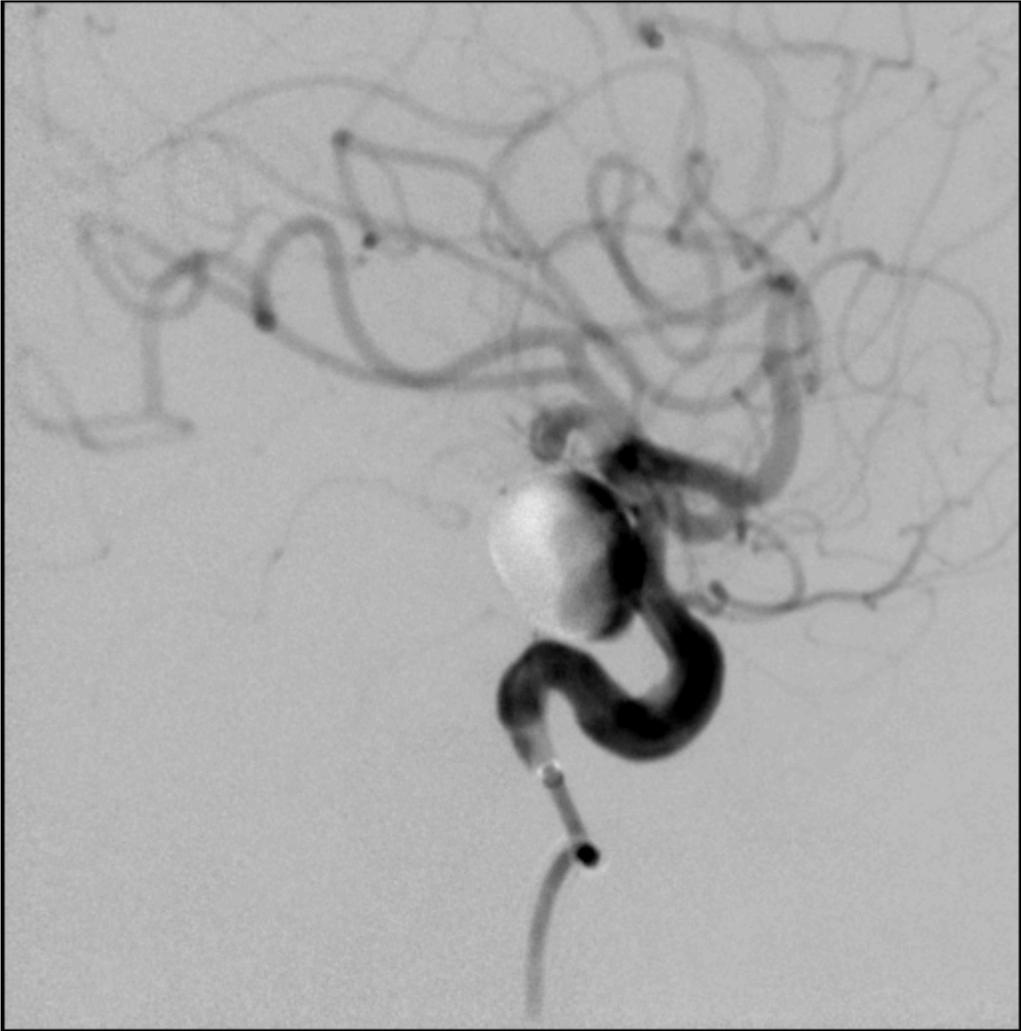

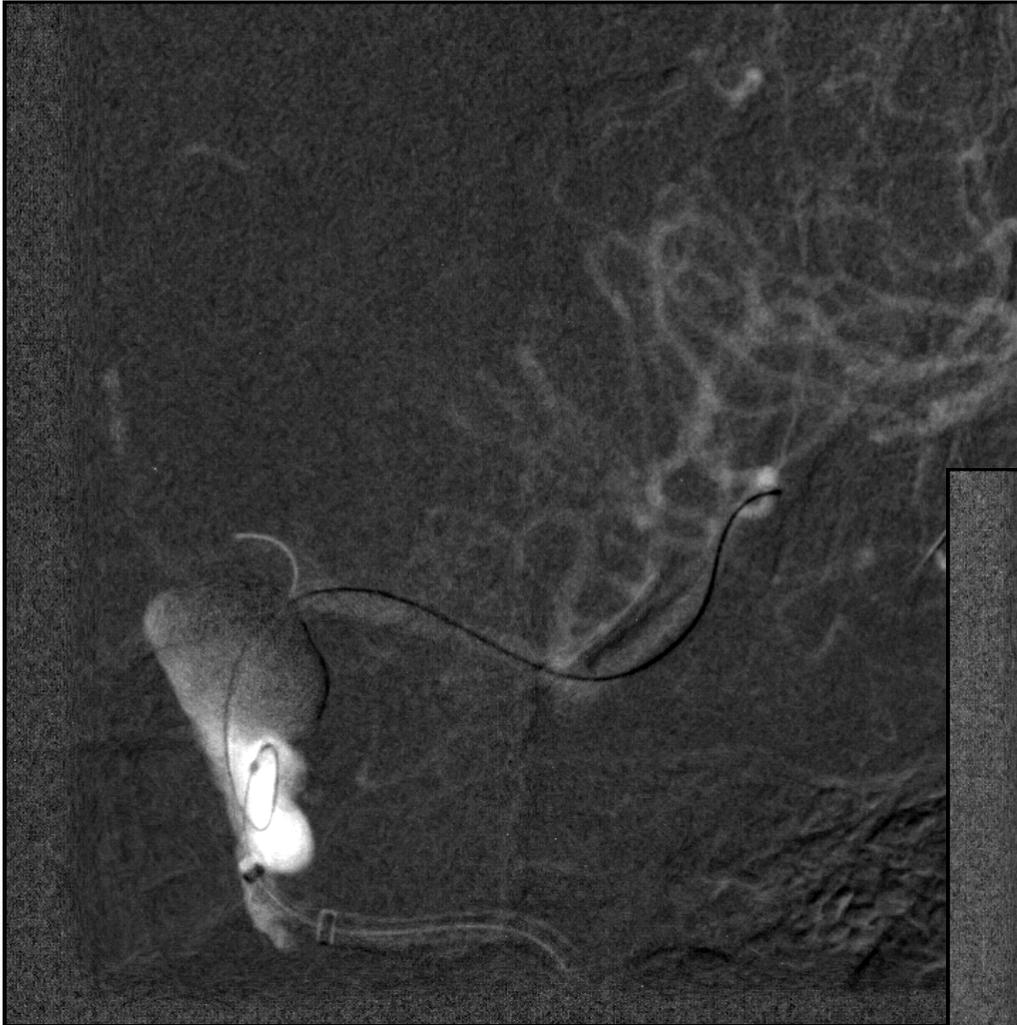

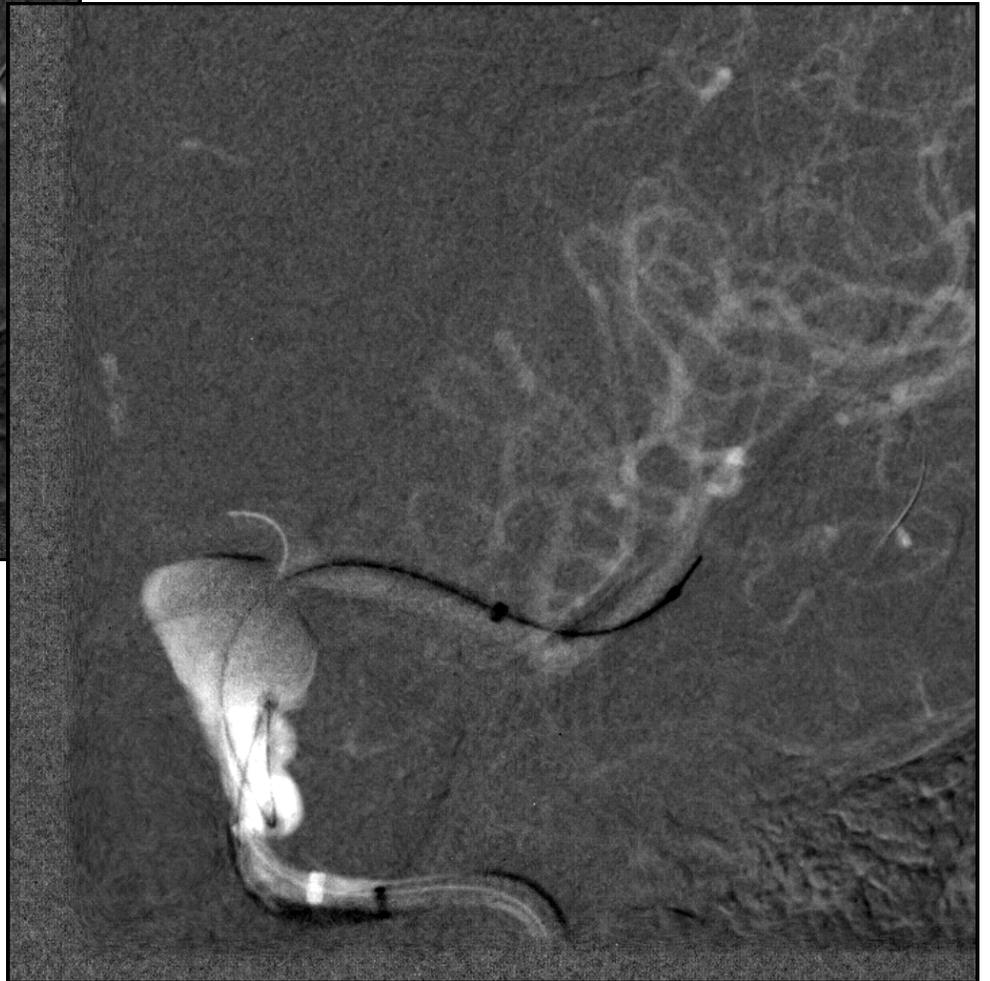

Offset + CAT5



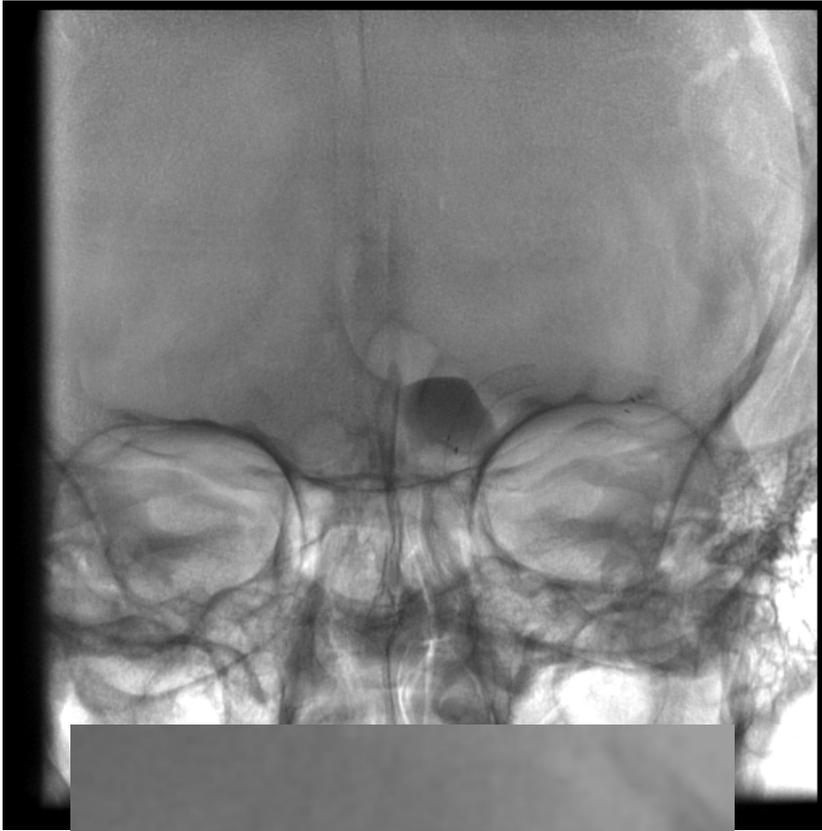

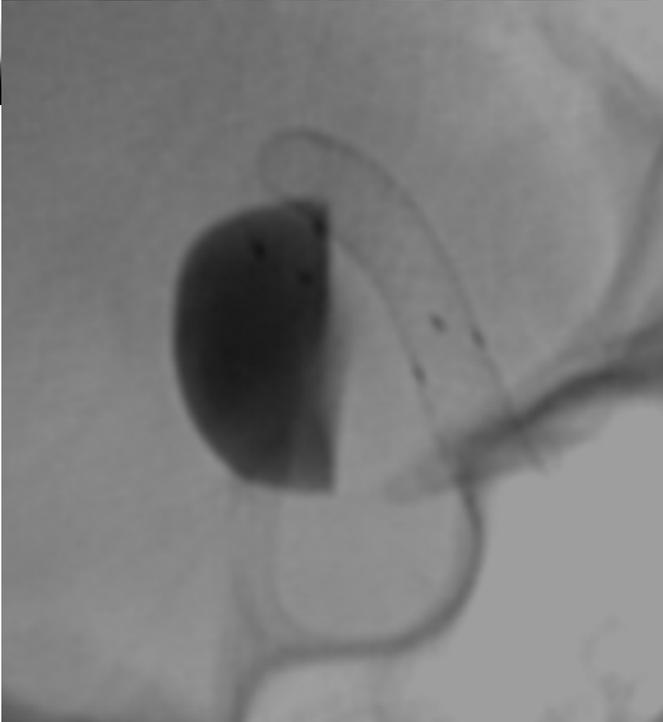

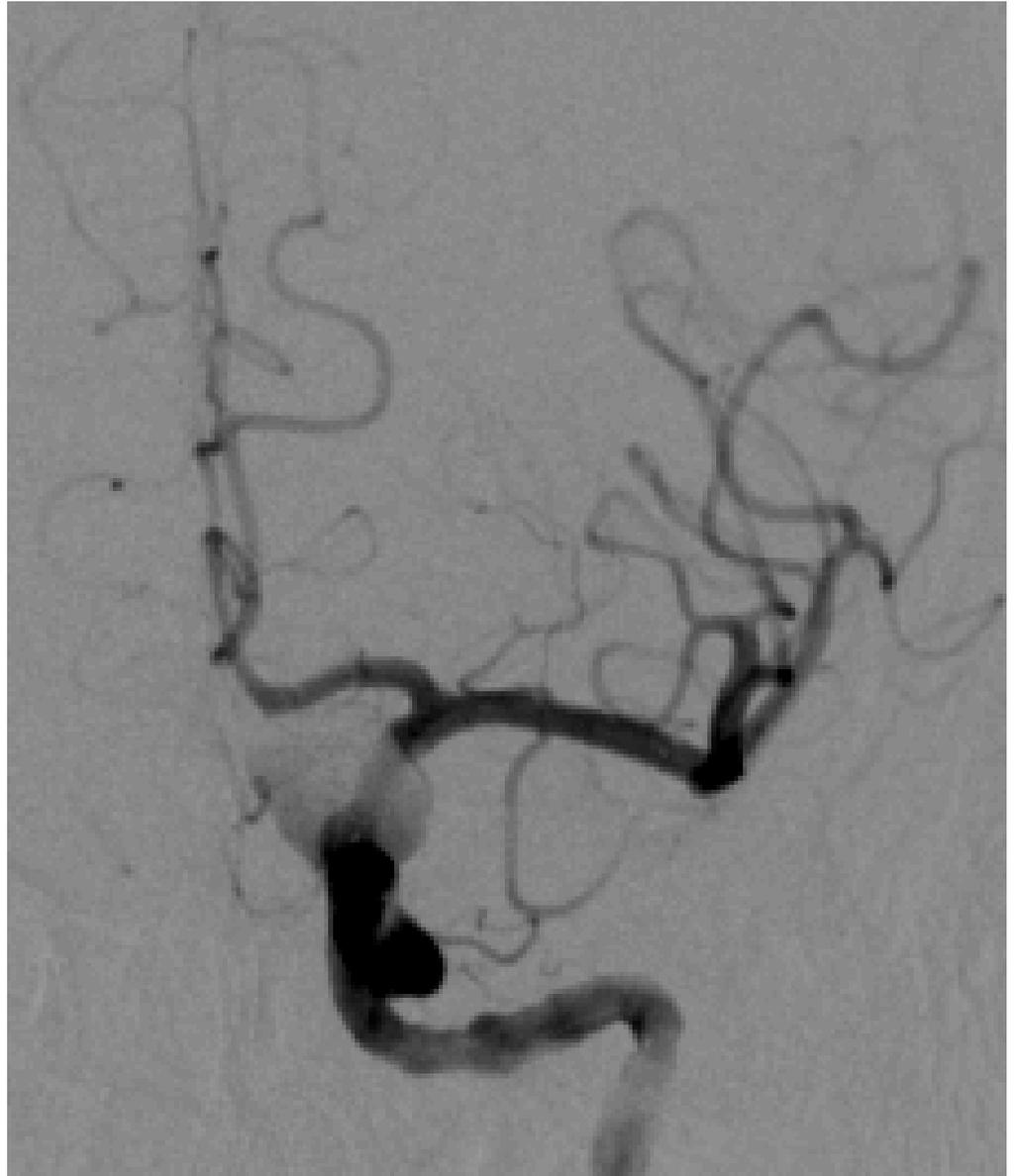

Caso 3

Oclusión basilar
Acceso radial derecho





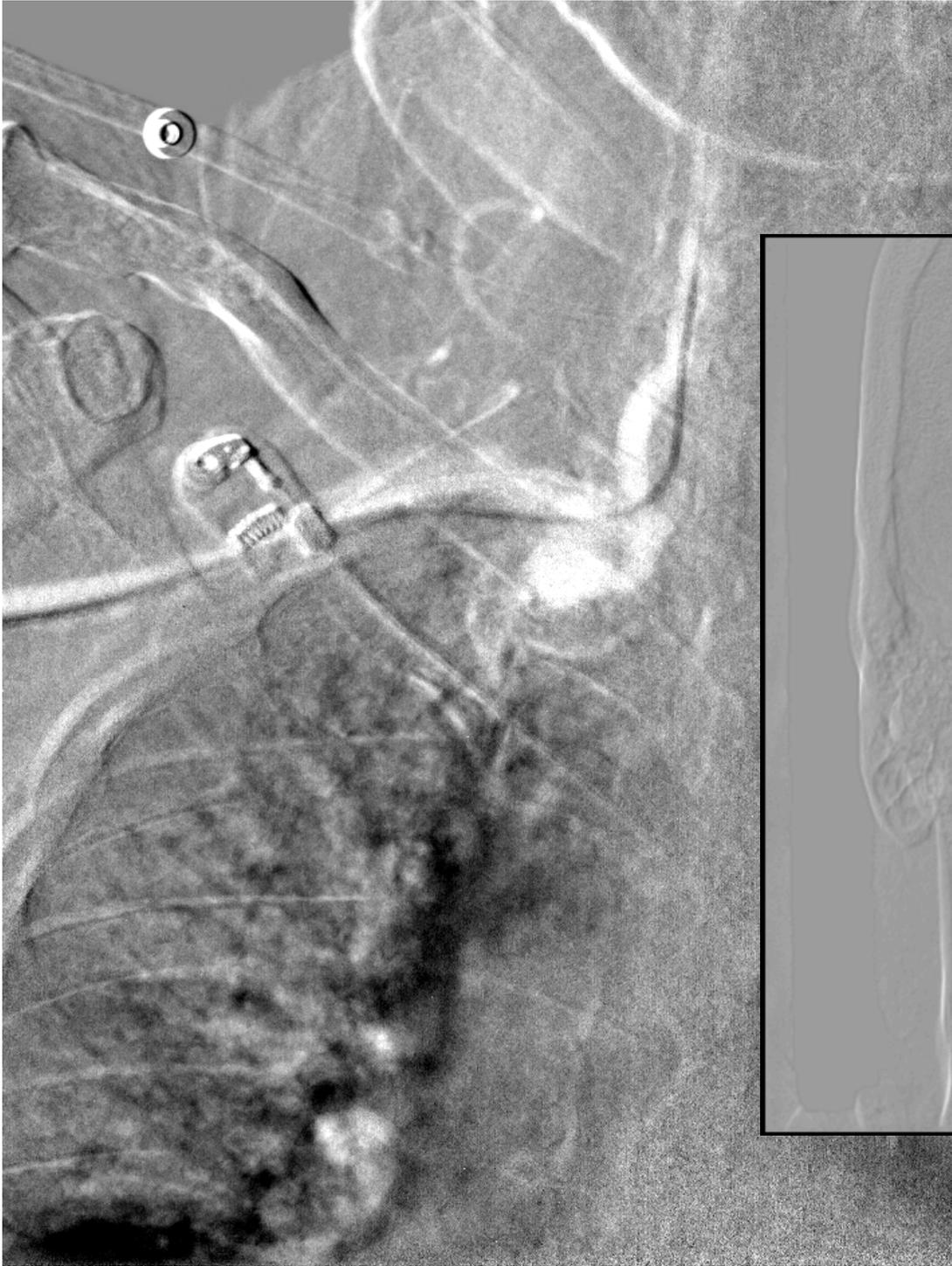

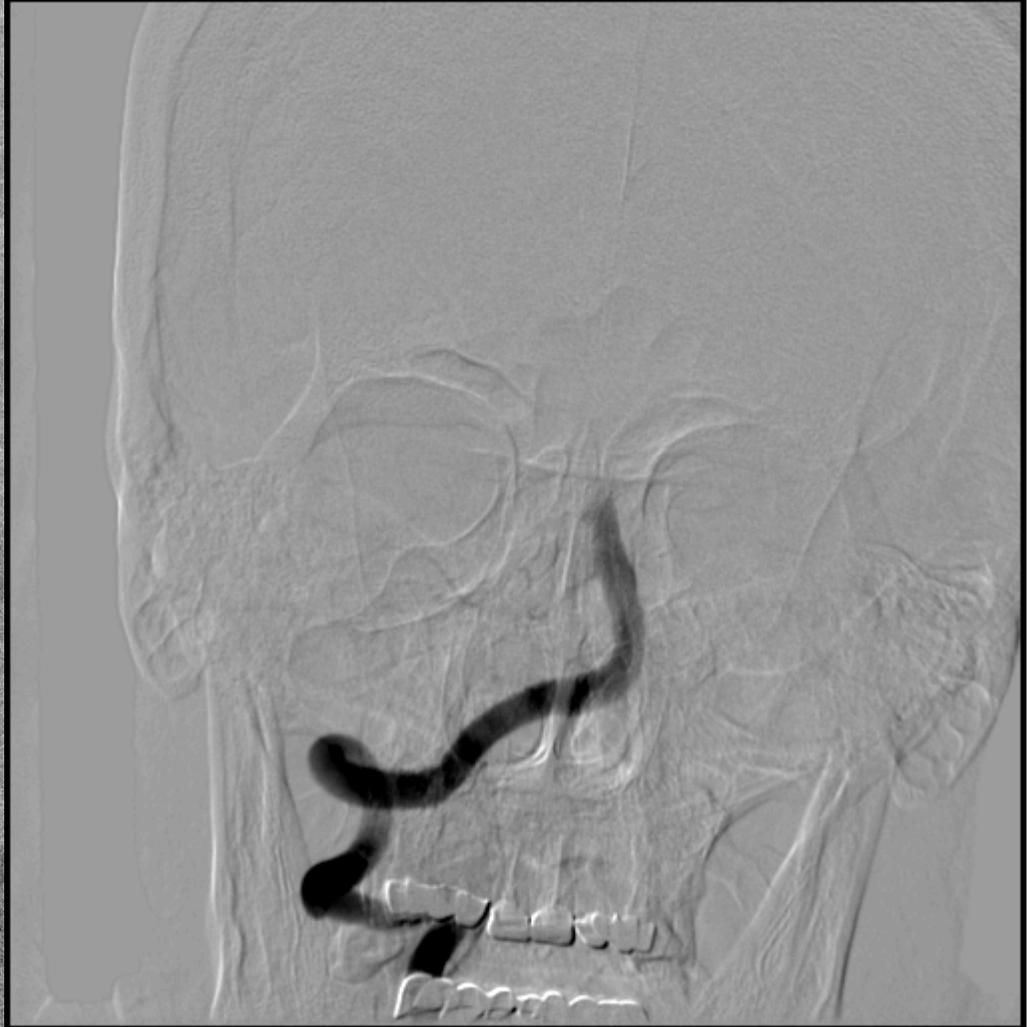

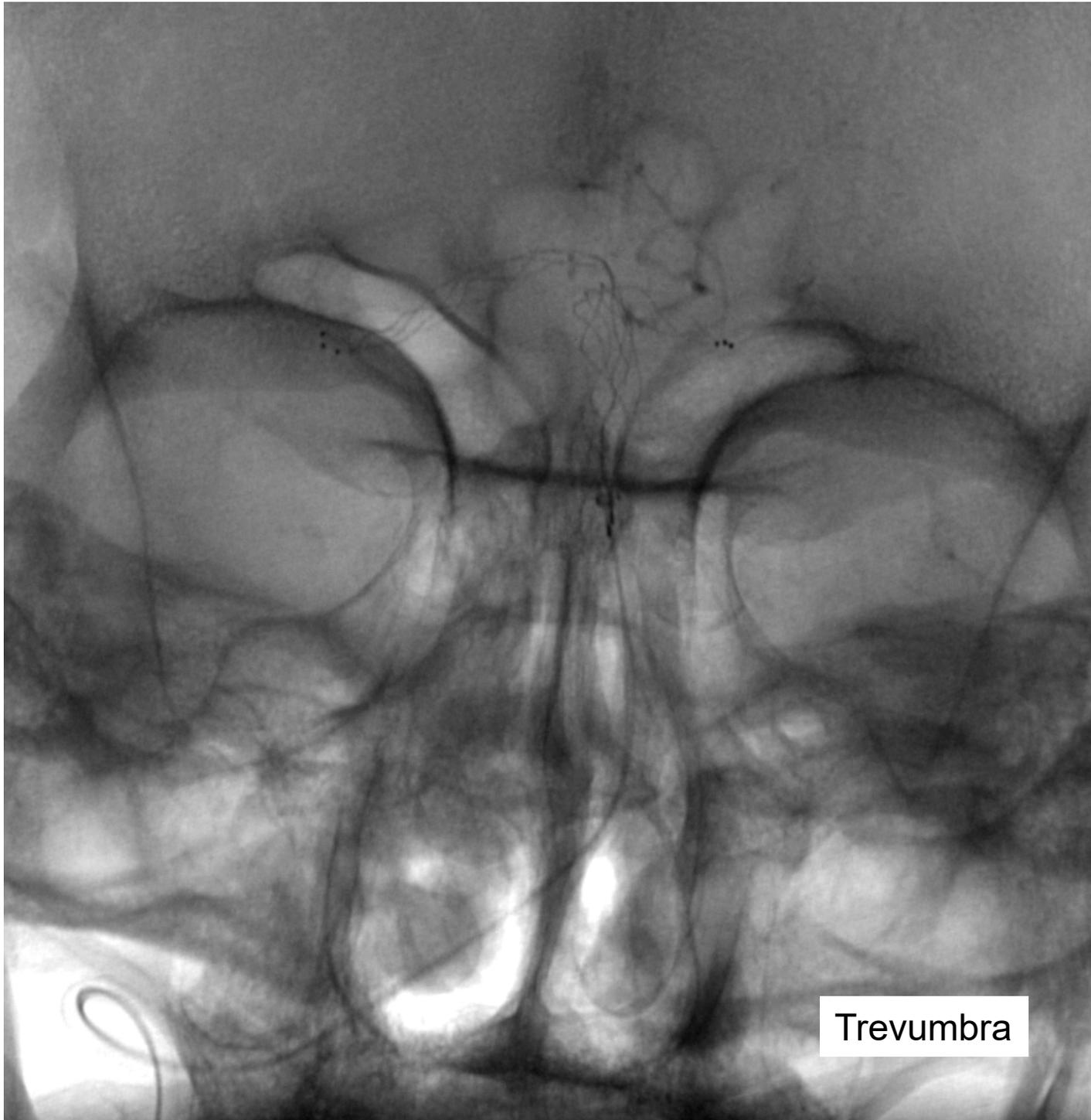

Trevumbra



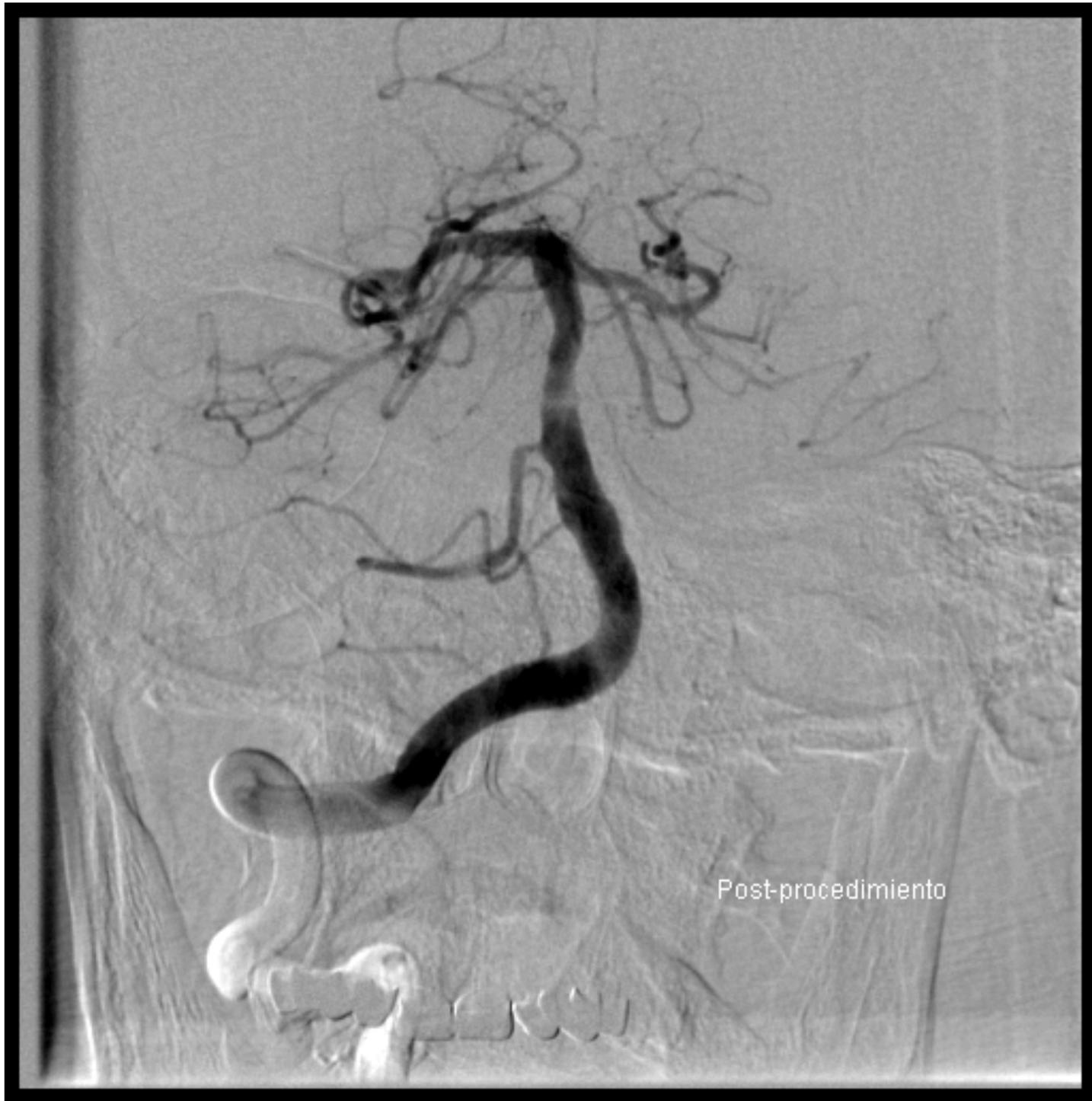

Post-procedimiento